**POSICIONAMIENTO MAMOGRÁFICO • COMPRESIÓN • FOCALIZACIÓN • MAGNIFICADO**

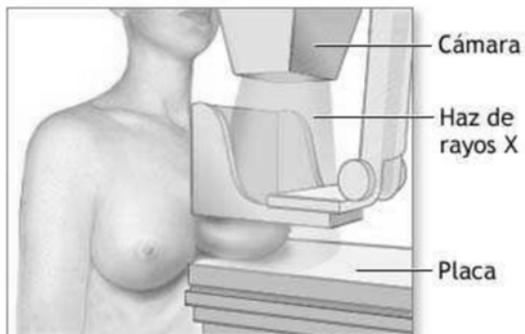

Para la mamografía, se comprime cada seno en sentido horizontal y luego oblicuo y se toma una imagen de rayos X desde cada posición

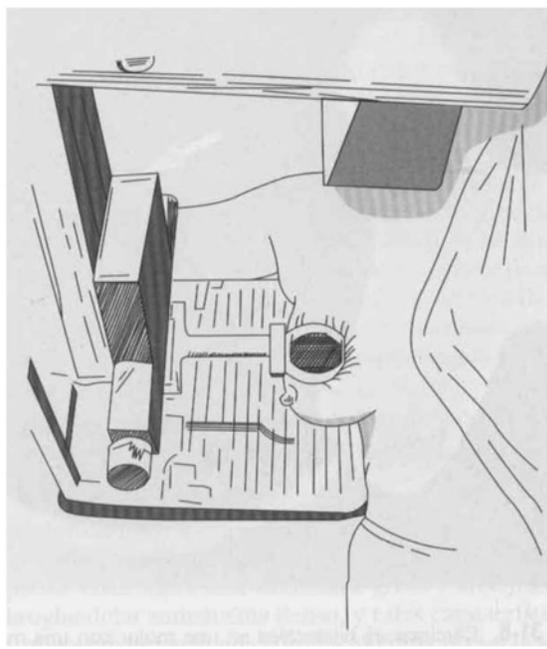

**ASIMETRÍA**

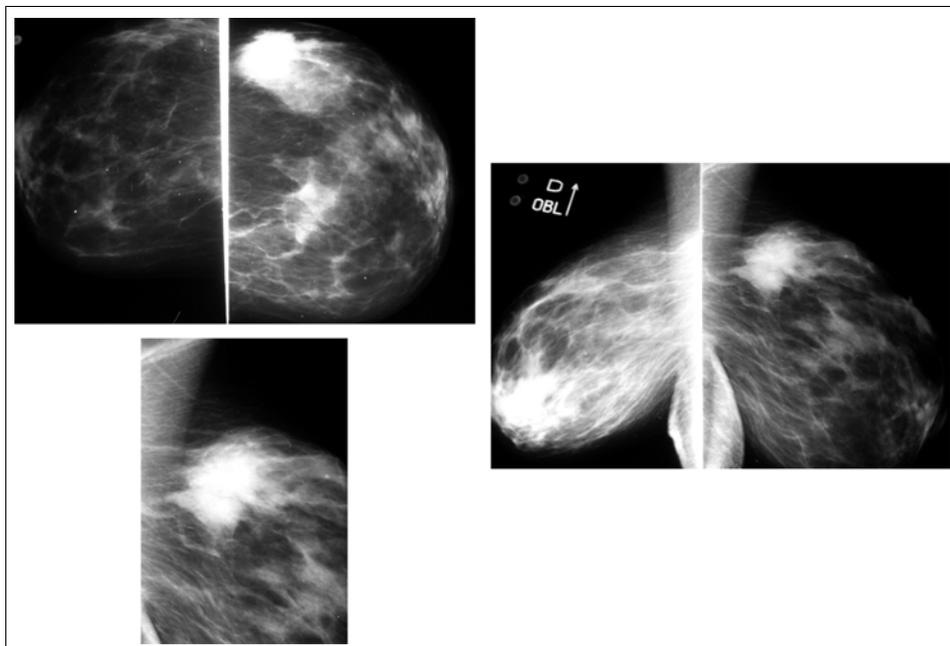

**ASIMETRÍA • MAGNIFICADO**

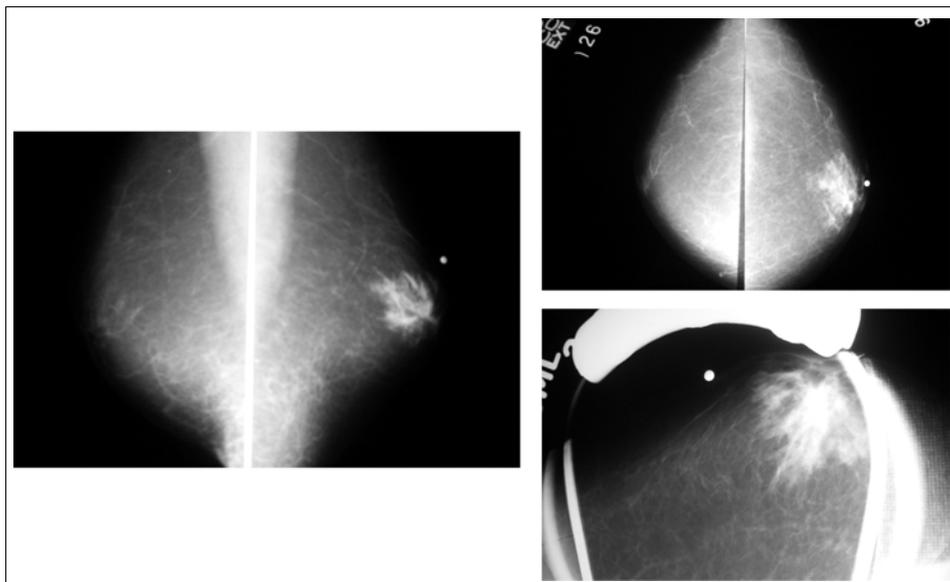

**ASIMETRÍA • MAGNIFICADO**

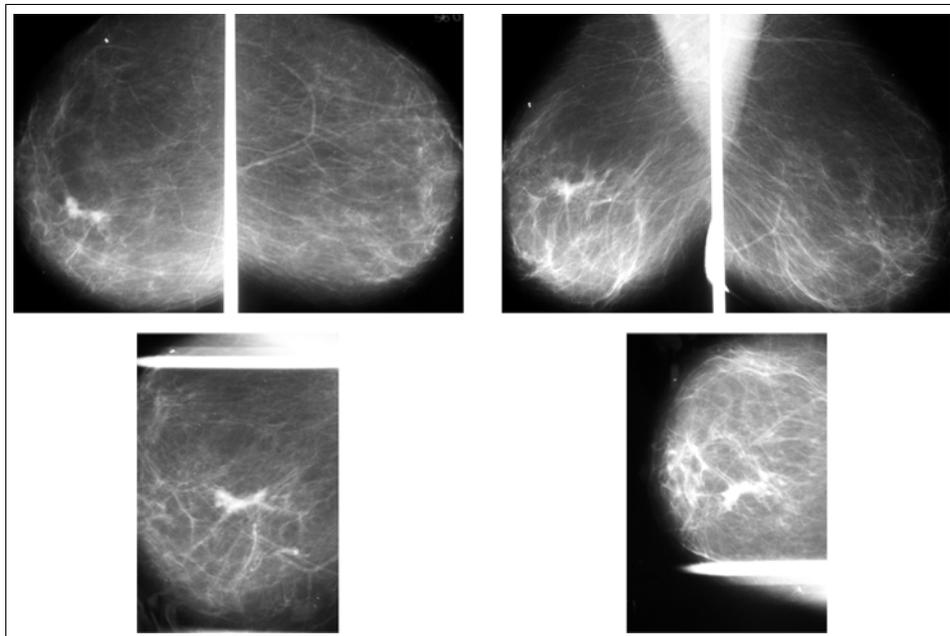

**DISTORSIÓN TISULAR • COMPRESIÓN • MARCACIÓN**

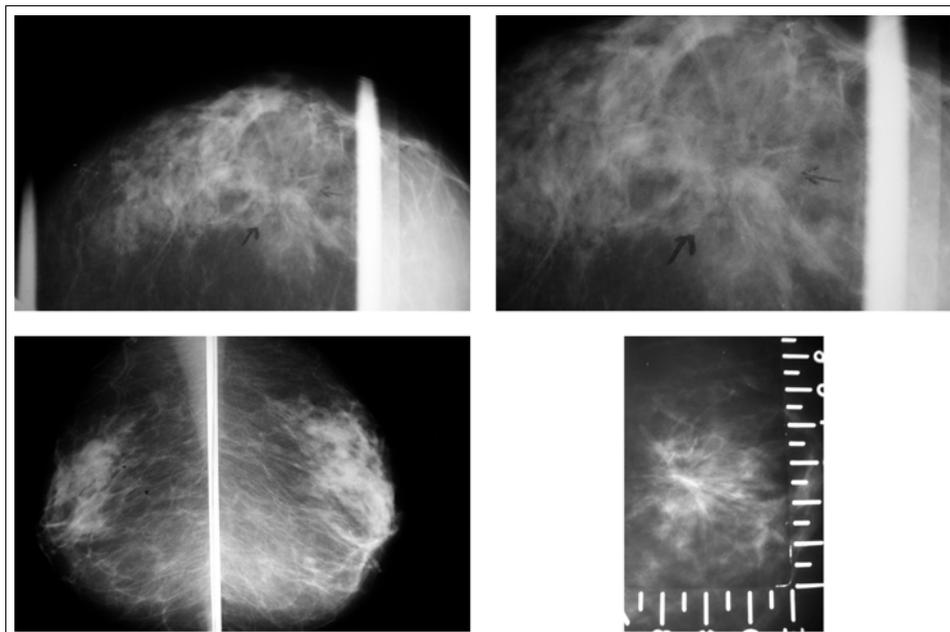

**DISTORSIÓN TISULAR • Rx DE PIEZA OPERATORIA**

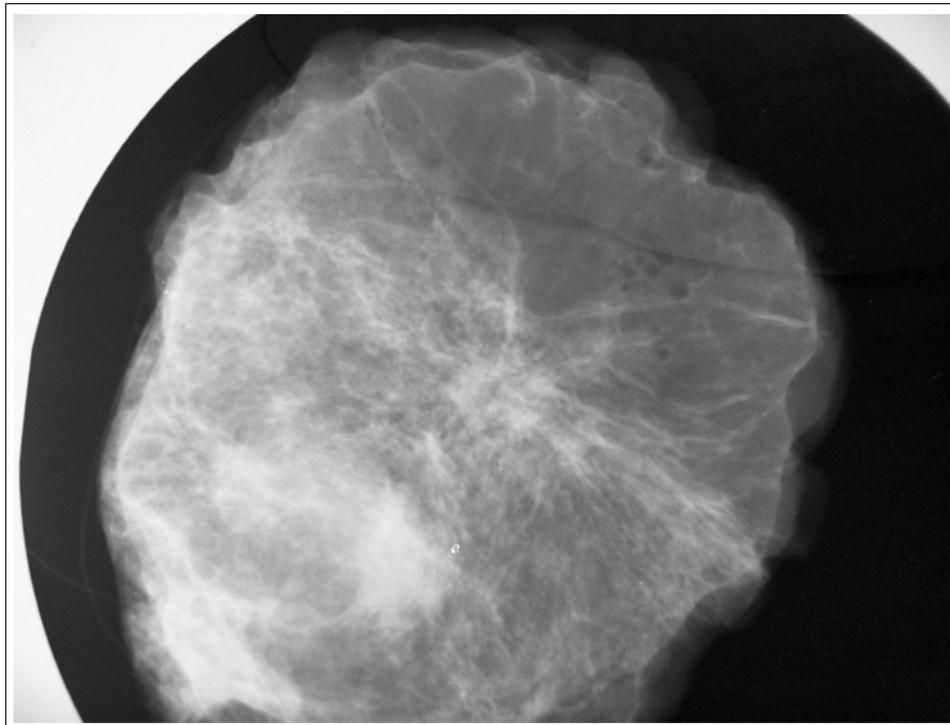

**DISTORSIÓN TISULAR**

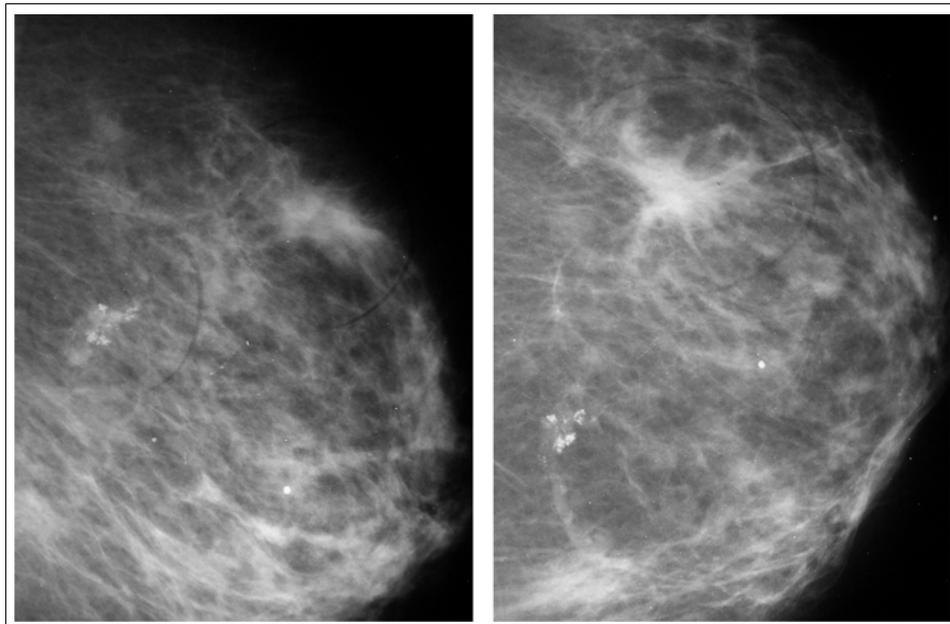

**MICROCALCIFICACIONES**

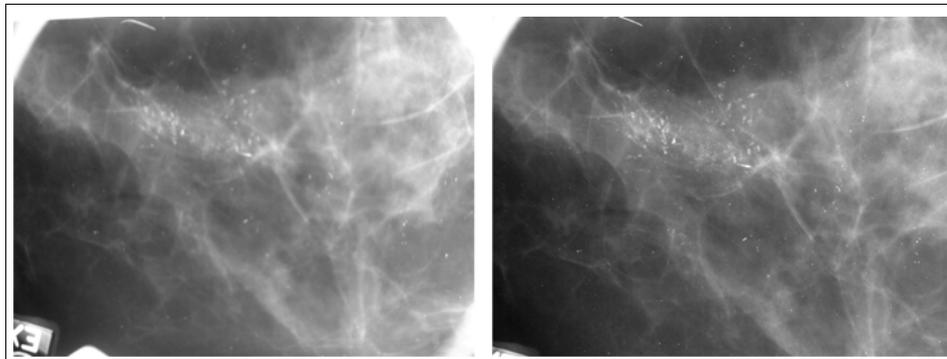

**MICROCALCIFICACIONES • MARCACIÓN**

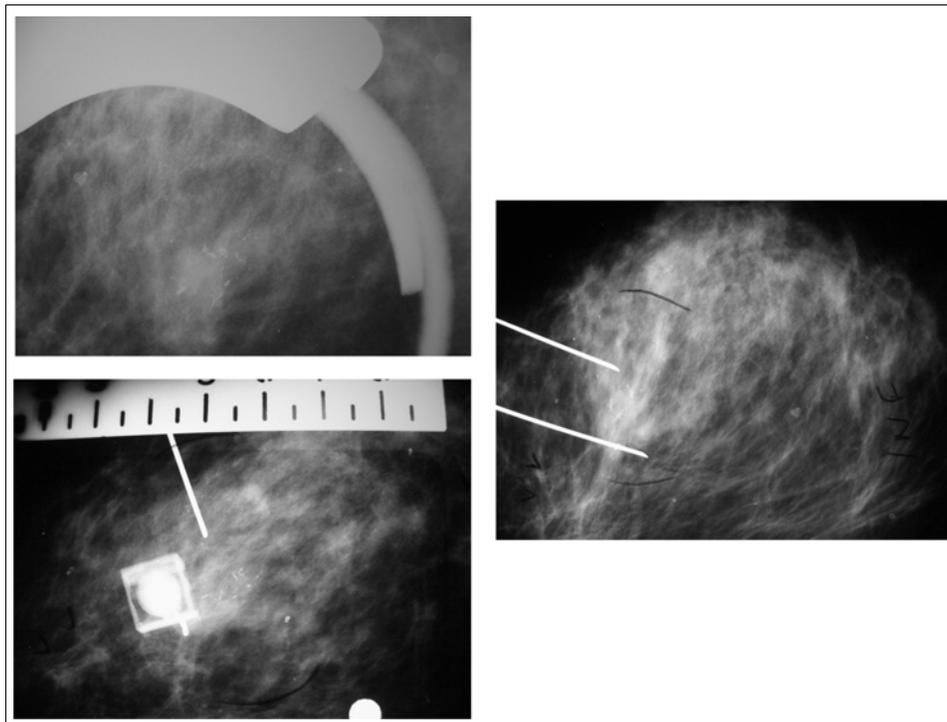

**CALCIFICACIONES MICROQUÍSTICAS**

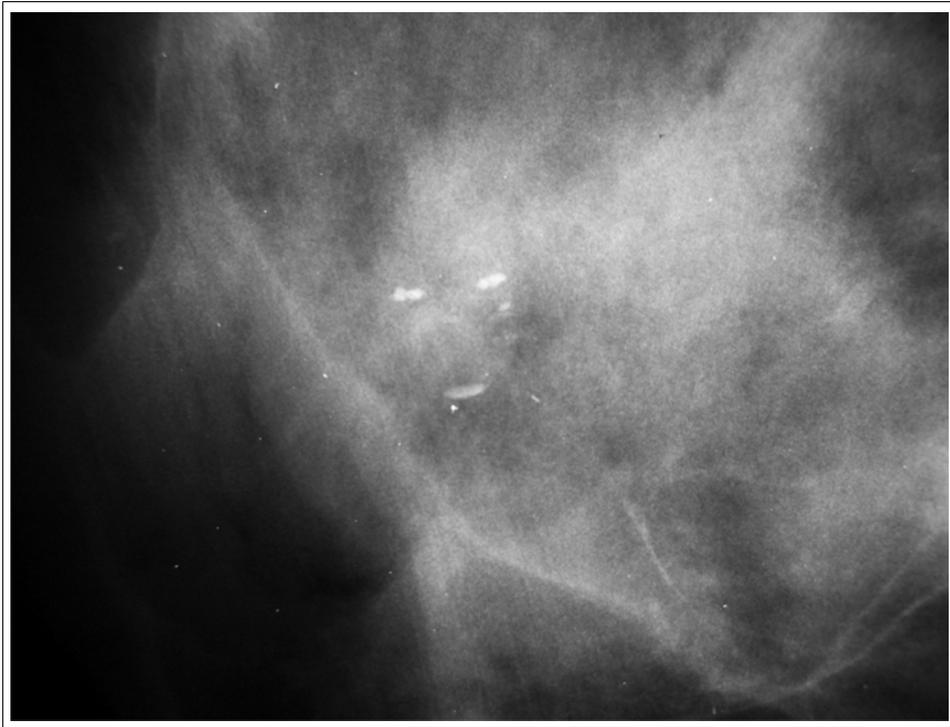

**CALCIFICACIÓN BENIGNA**

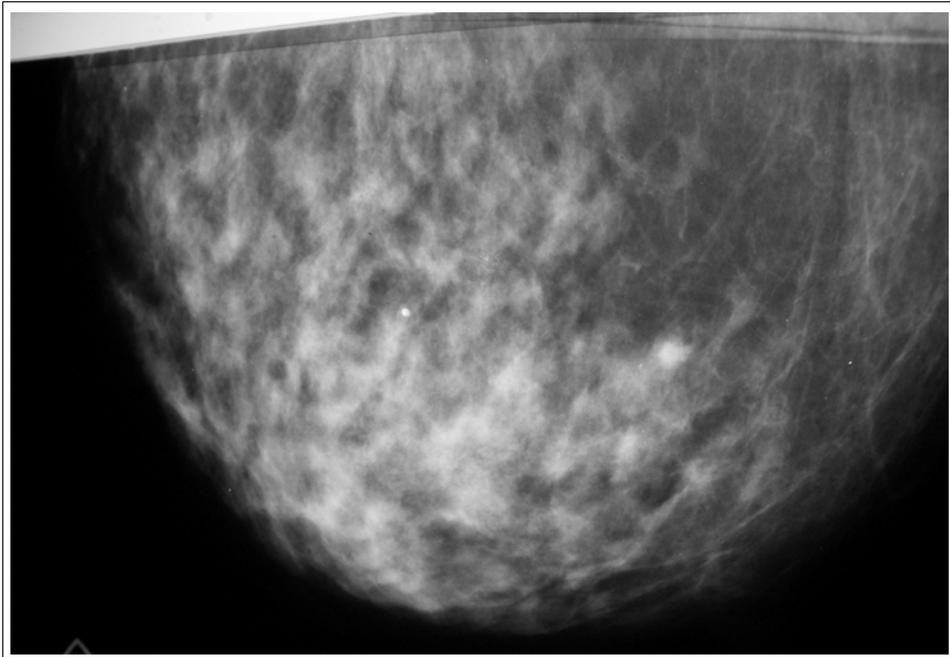

**MICROCALCIFICACIONES AGRUPADAS**

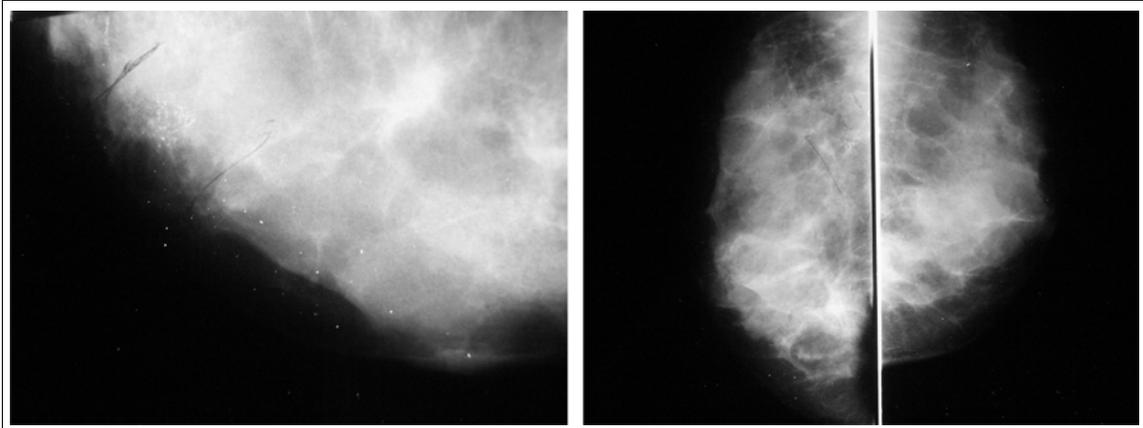

**FA CALCIFICADO**

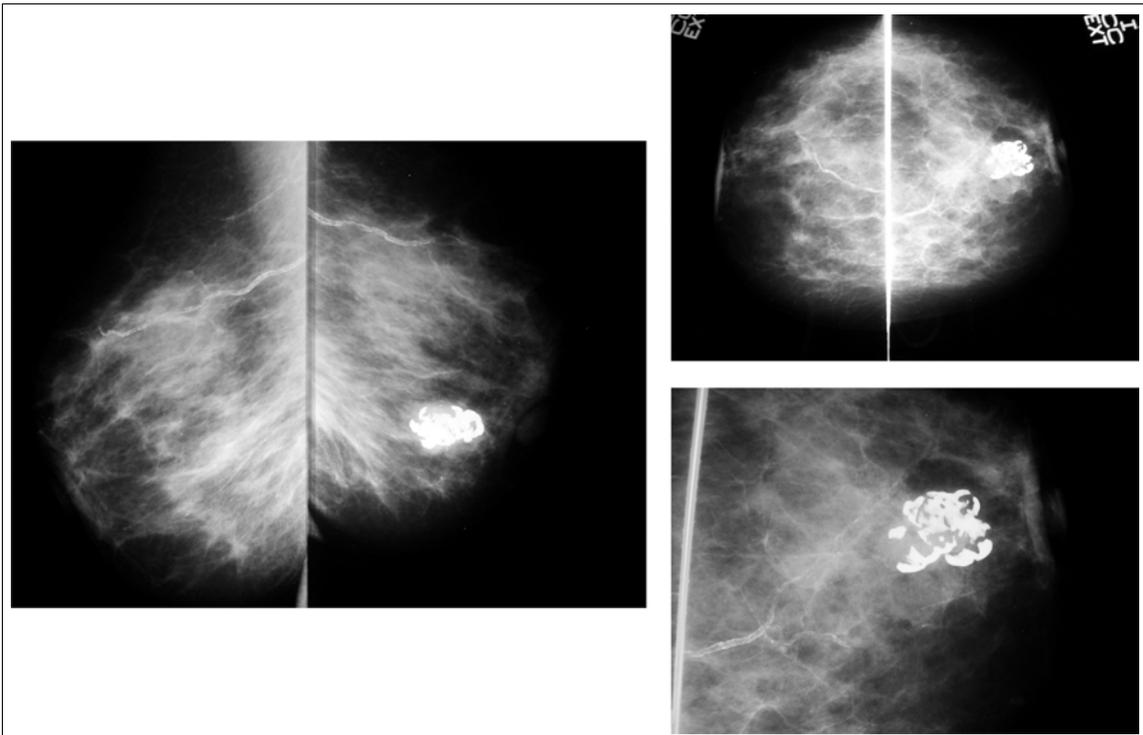

**MICROCALCIFICACIONES • PUNCIÓN**

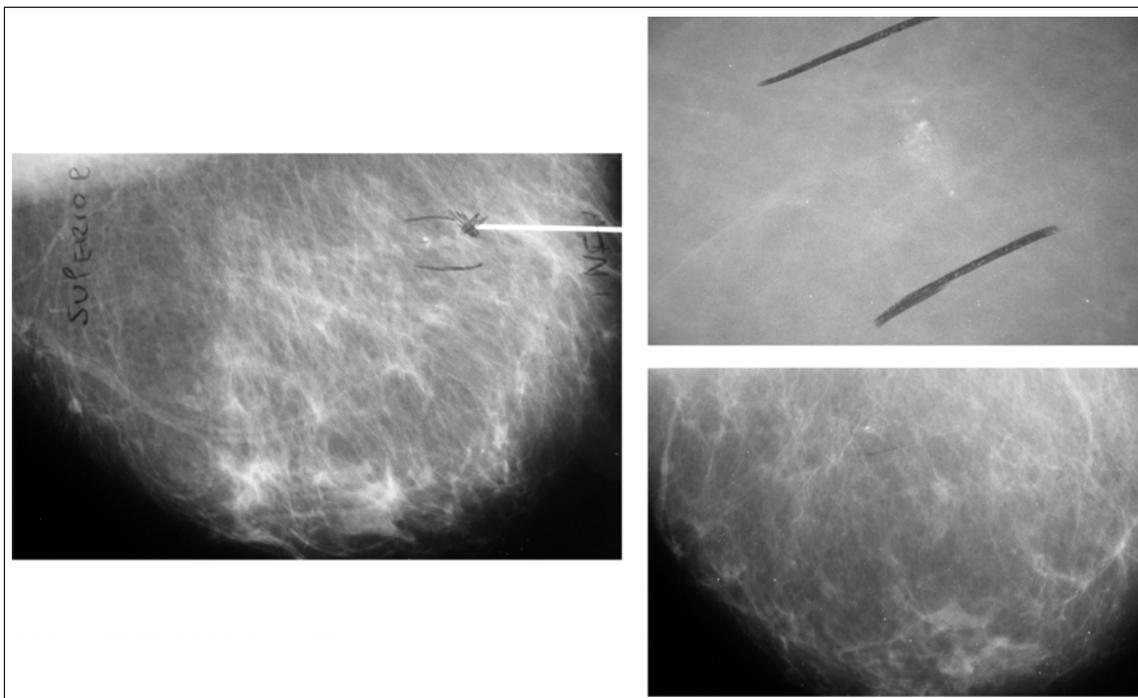

**MICROCALCIFICACIONES • MAGNIFICADO • Rx DE PIEZA OPERATORIA**

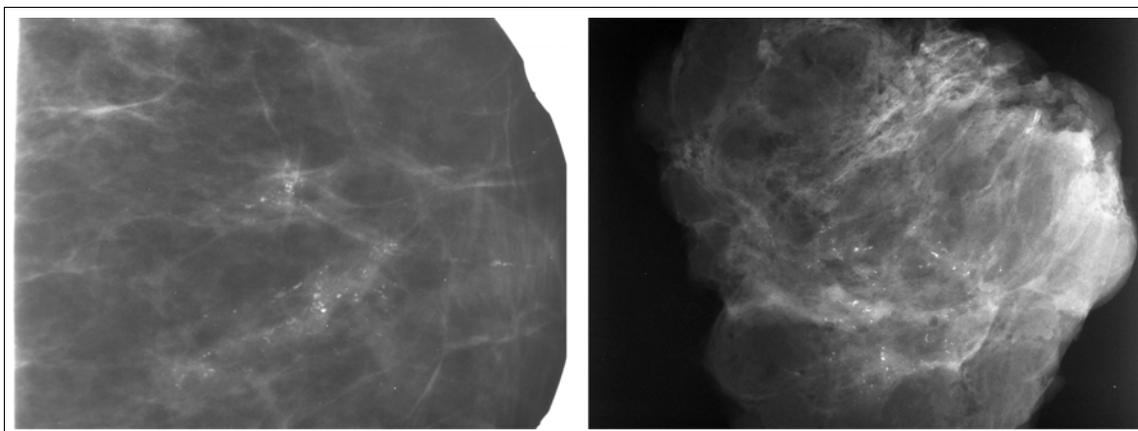

**FA CALCIFICADO**

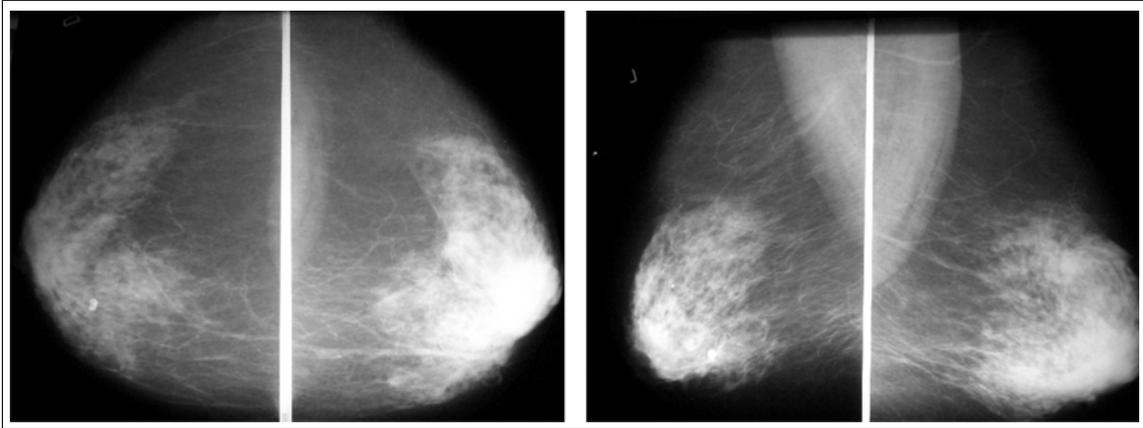

**MICROCALCIFICACIONES AGRUPADAS**

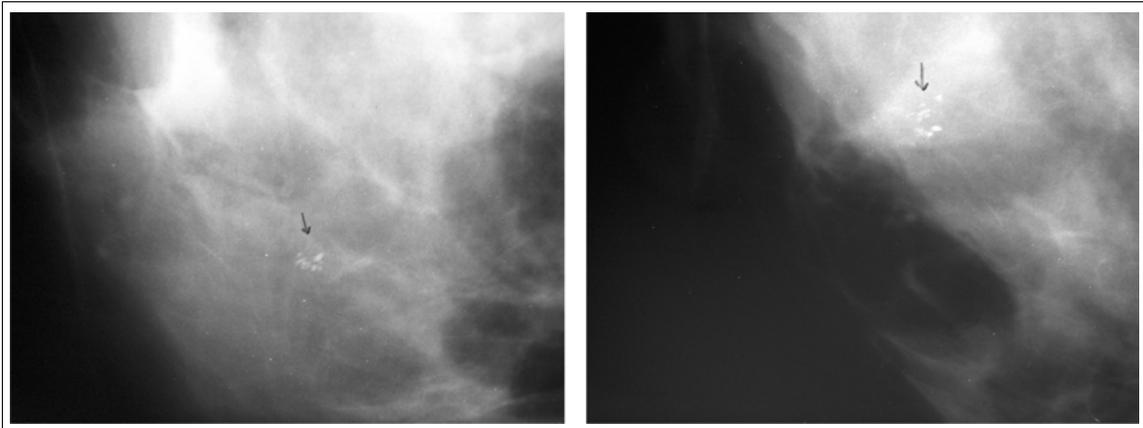

**NÓDULO**

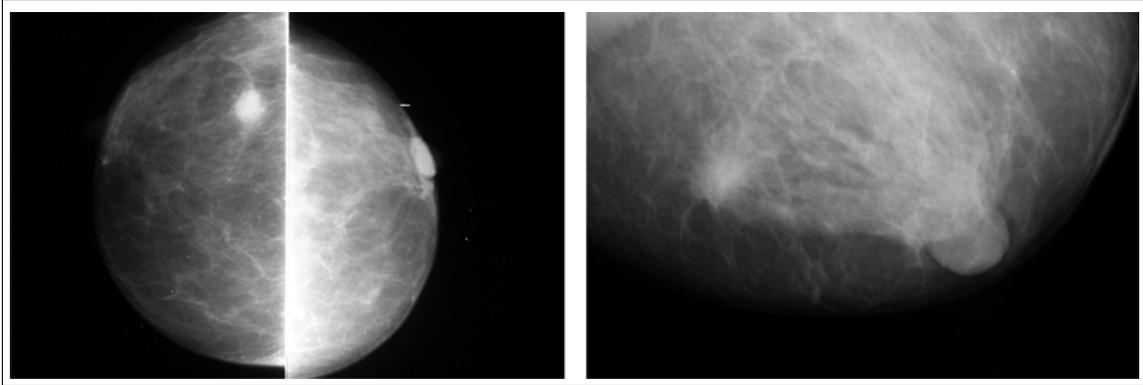

**NÓDULO**



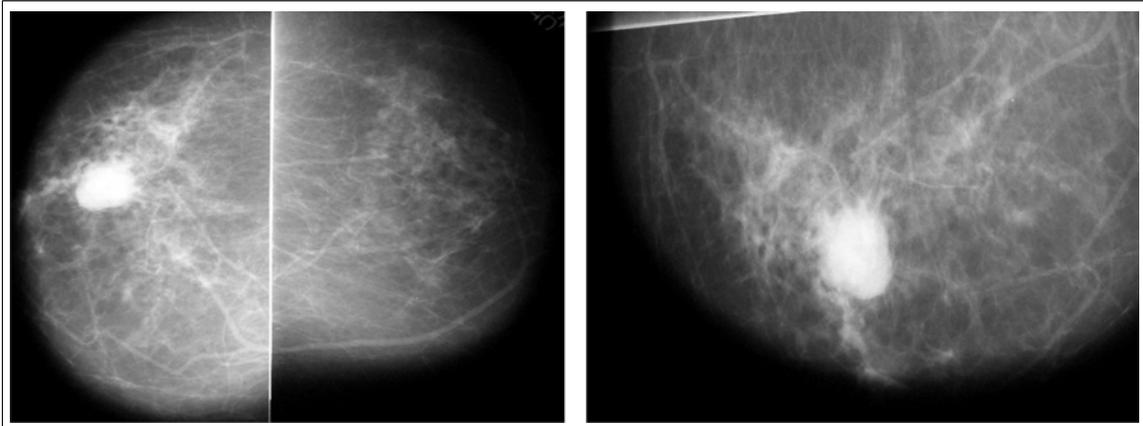

NÓDULO • EVOLUCIÓN MAMOGRÁFICA

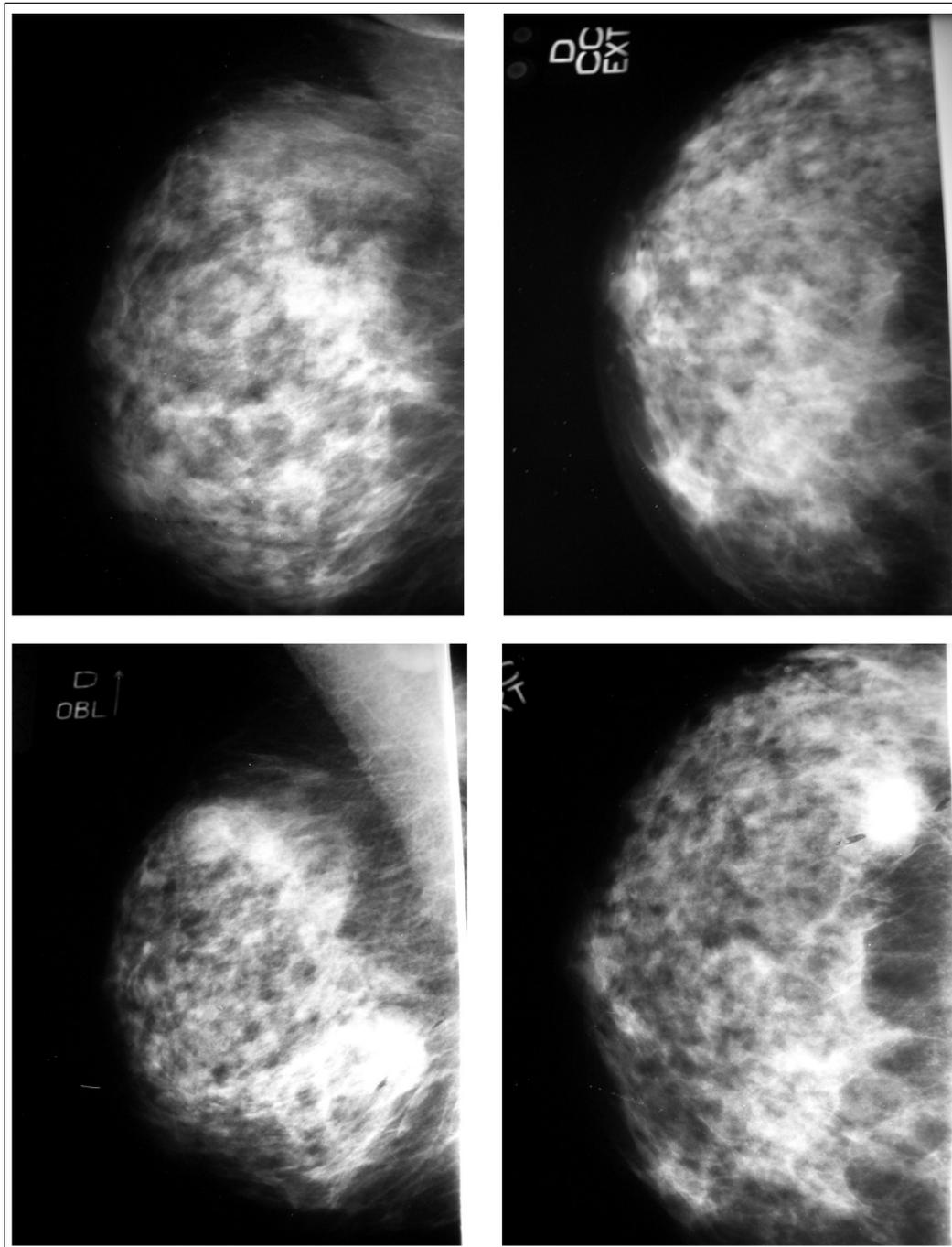

**NÓDULO • MAGNIFICADO**

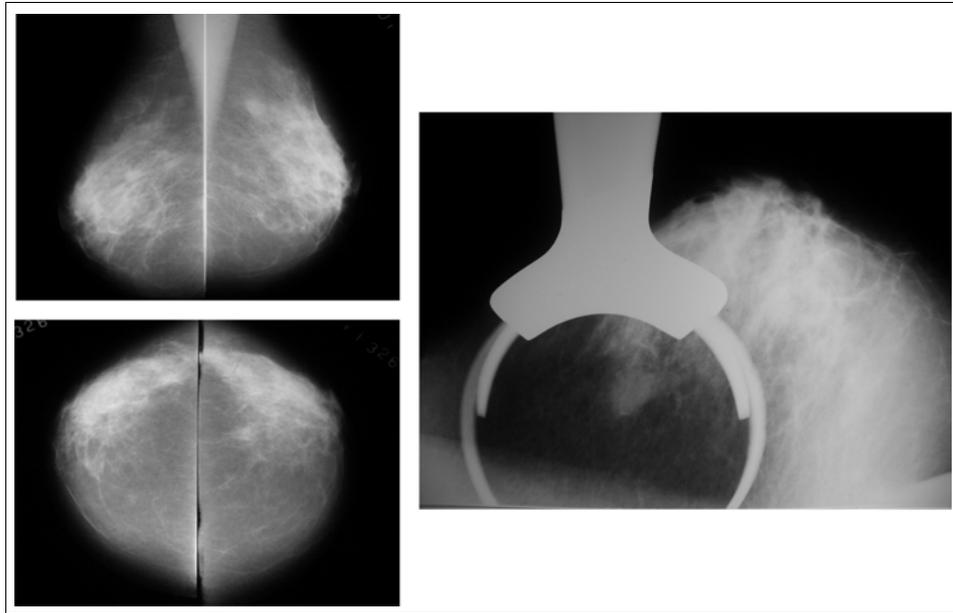

**NÓDULOS**

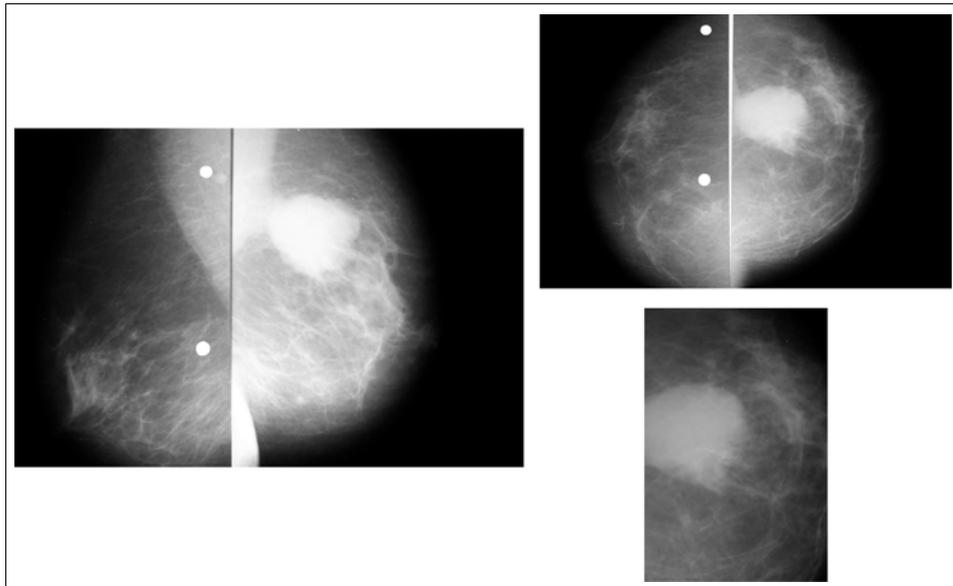

**NÓDULO • REEMPLAZO MI**

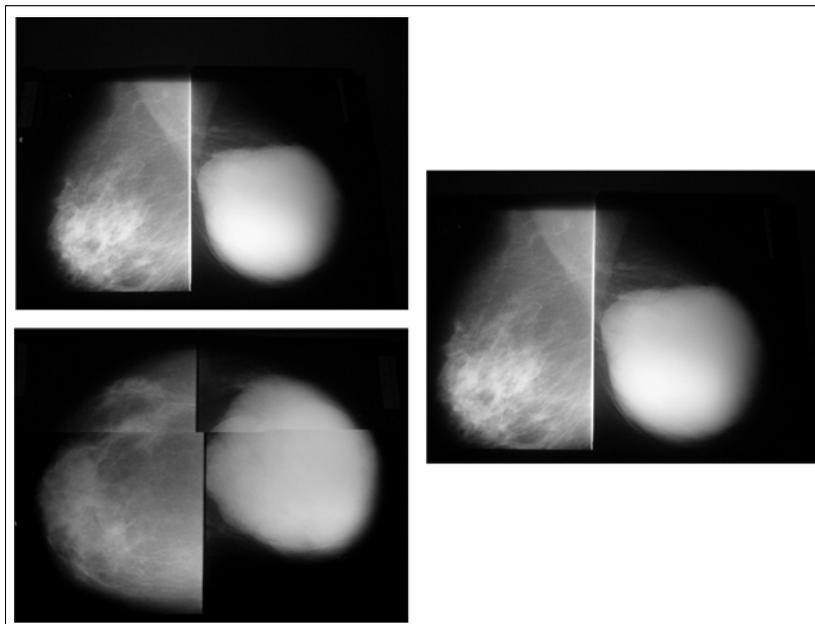

**NÓDULO**

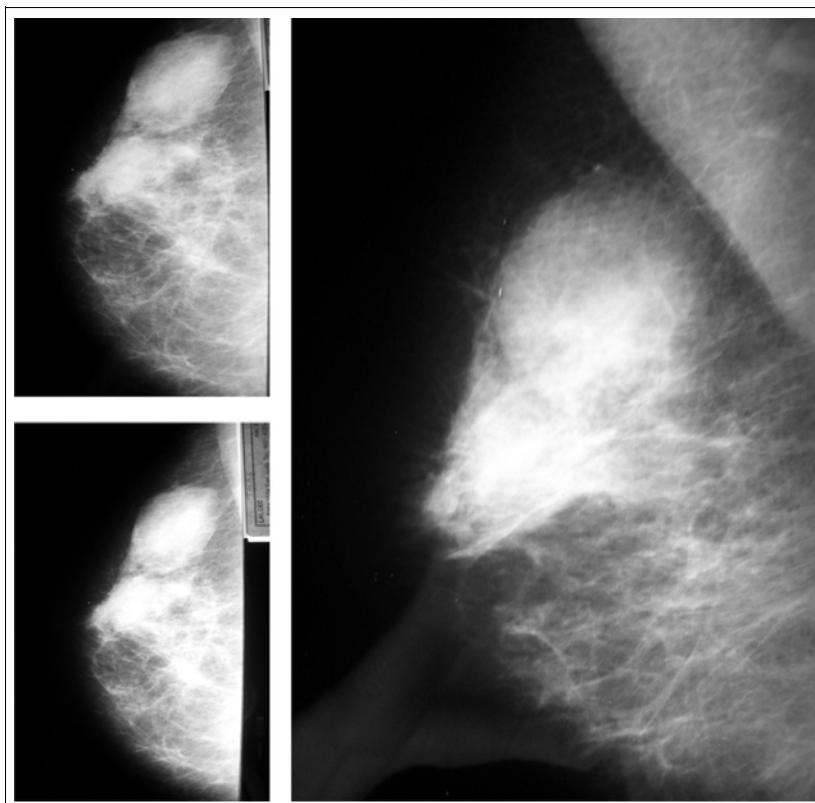

**NÓDULO**

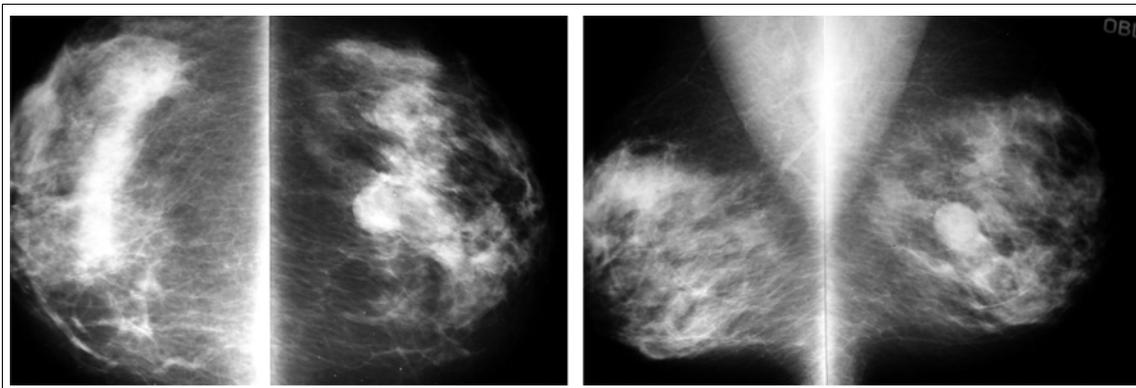

**NÓDULO • FOCALIZACIÓN**

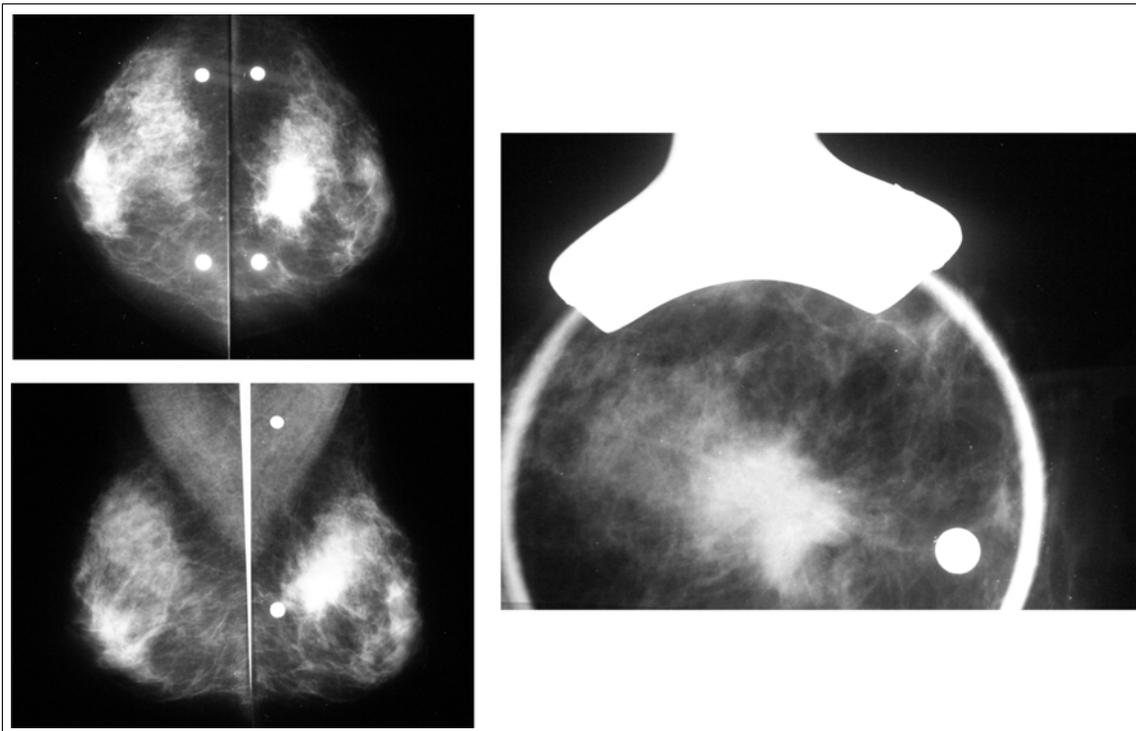

**NÓDULO DE MAMA**

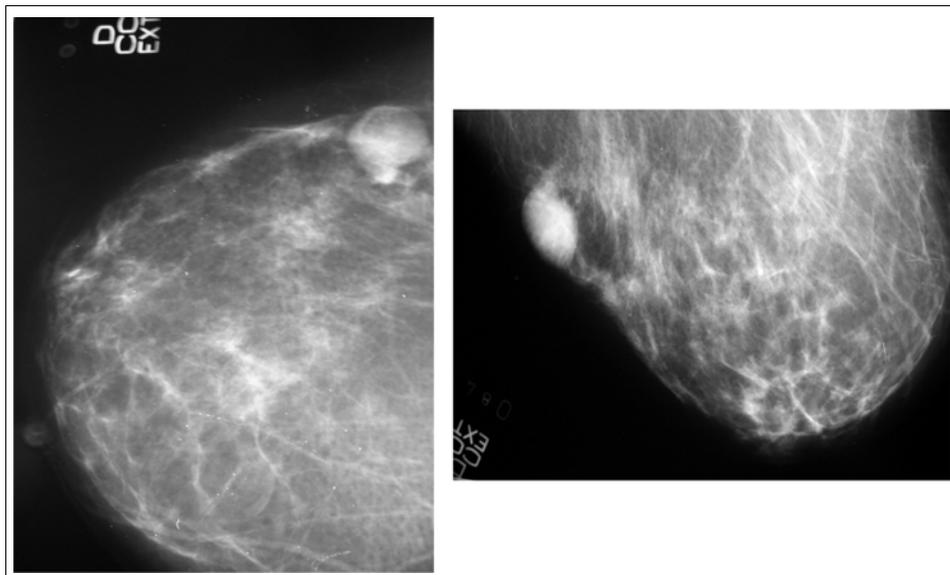

**NÓDULO ESPICULADO MÁS MIC**

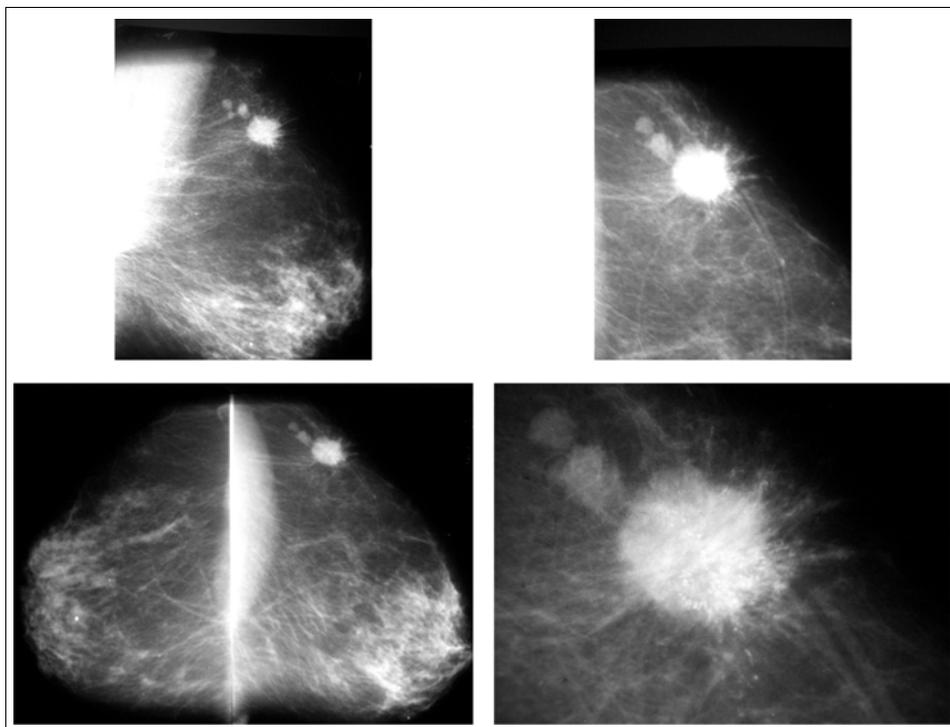

**NÓDULO ESPICULADO**

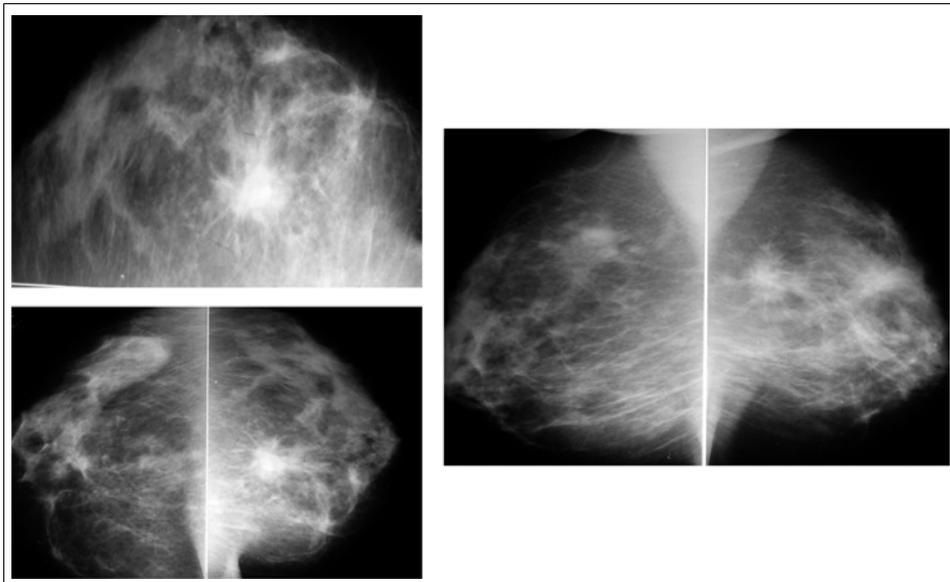

**NÓDULO • CONCILIACIÓN**





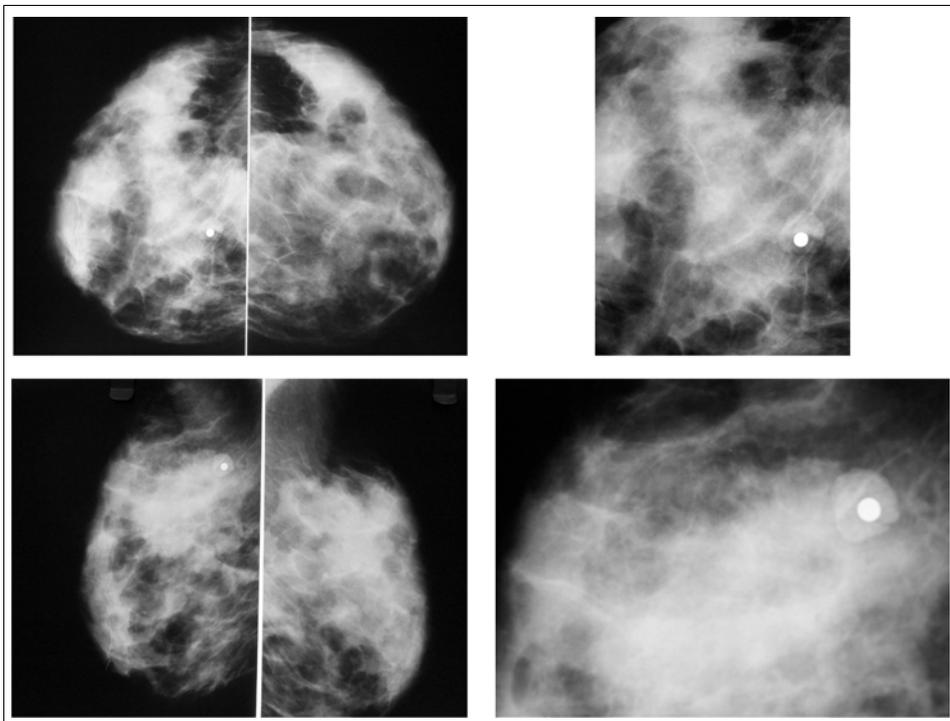

**GLÁNDULAS MAMARIAS SUPERNUMERARIAS**



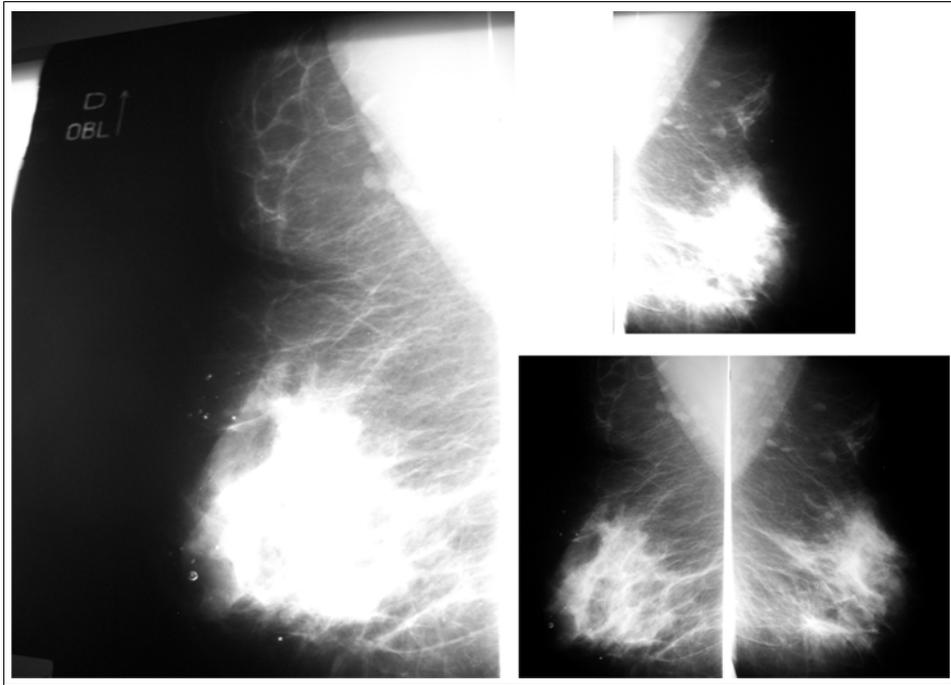

**MAMA SUPERNUMERARIA**

